V1461



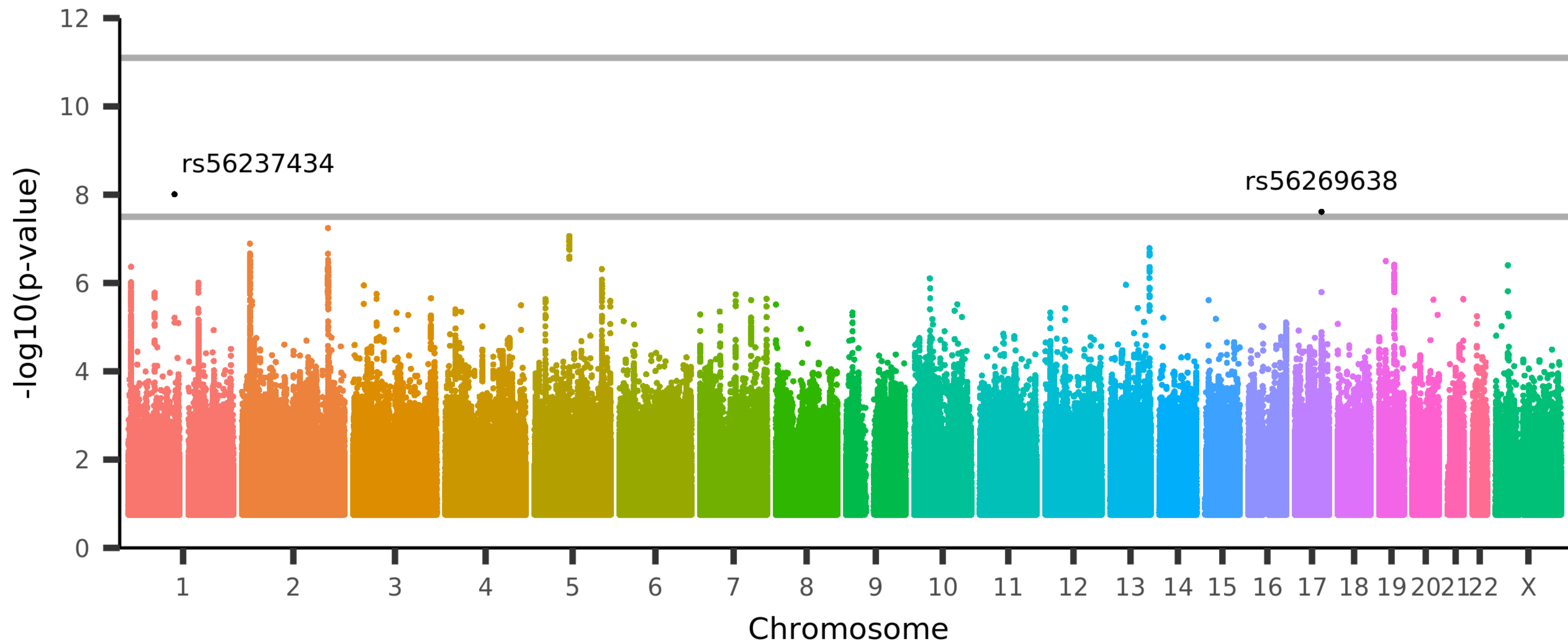

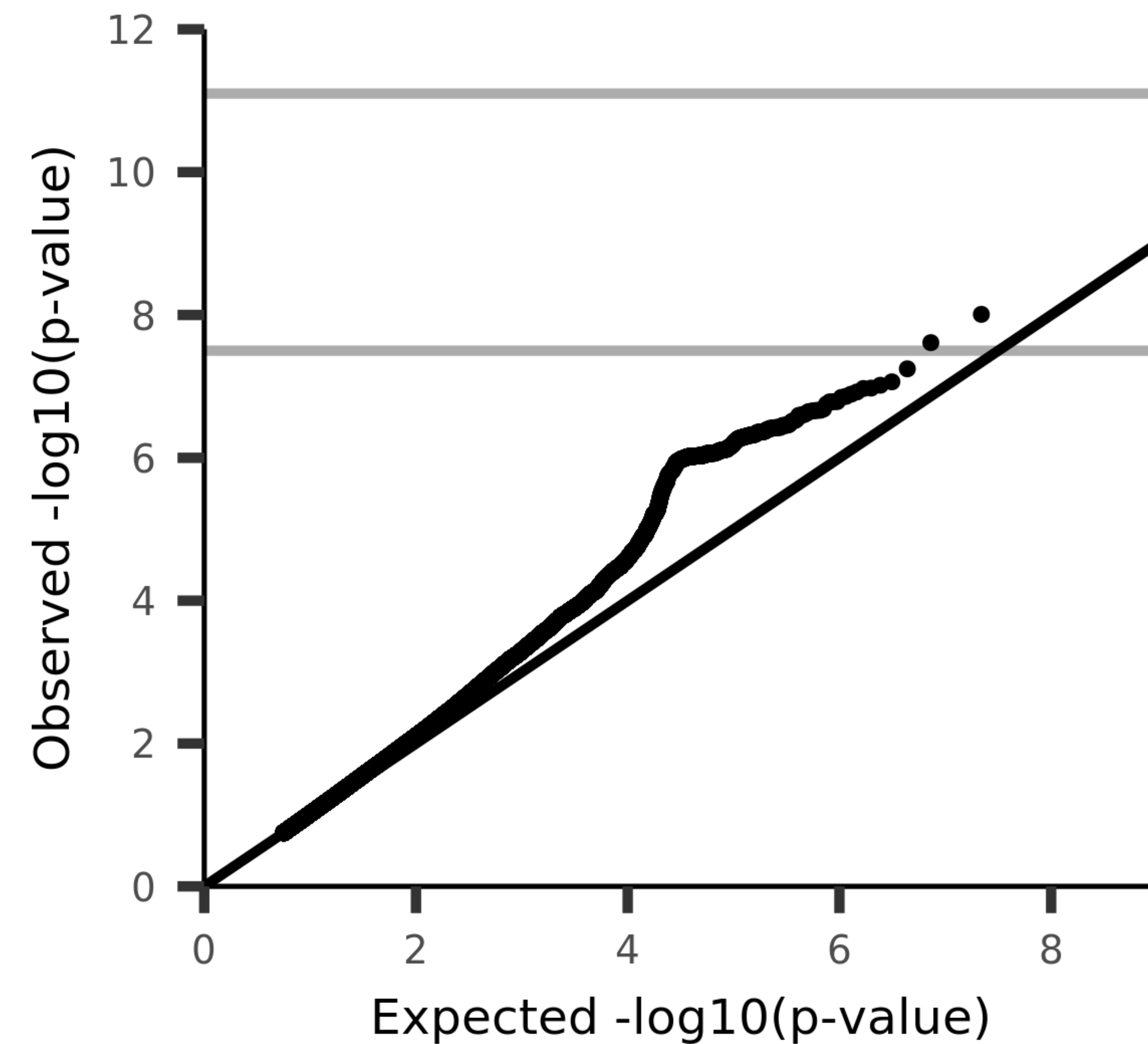

UKB_ID 25065, (IDP_dMRI_TBSS_FA_Medial_lemniscus_L)
Mean FA (fractional anisotropy) in medial lemniscus (left) on FA skeleton (from dMRI data)