V1554



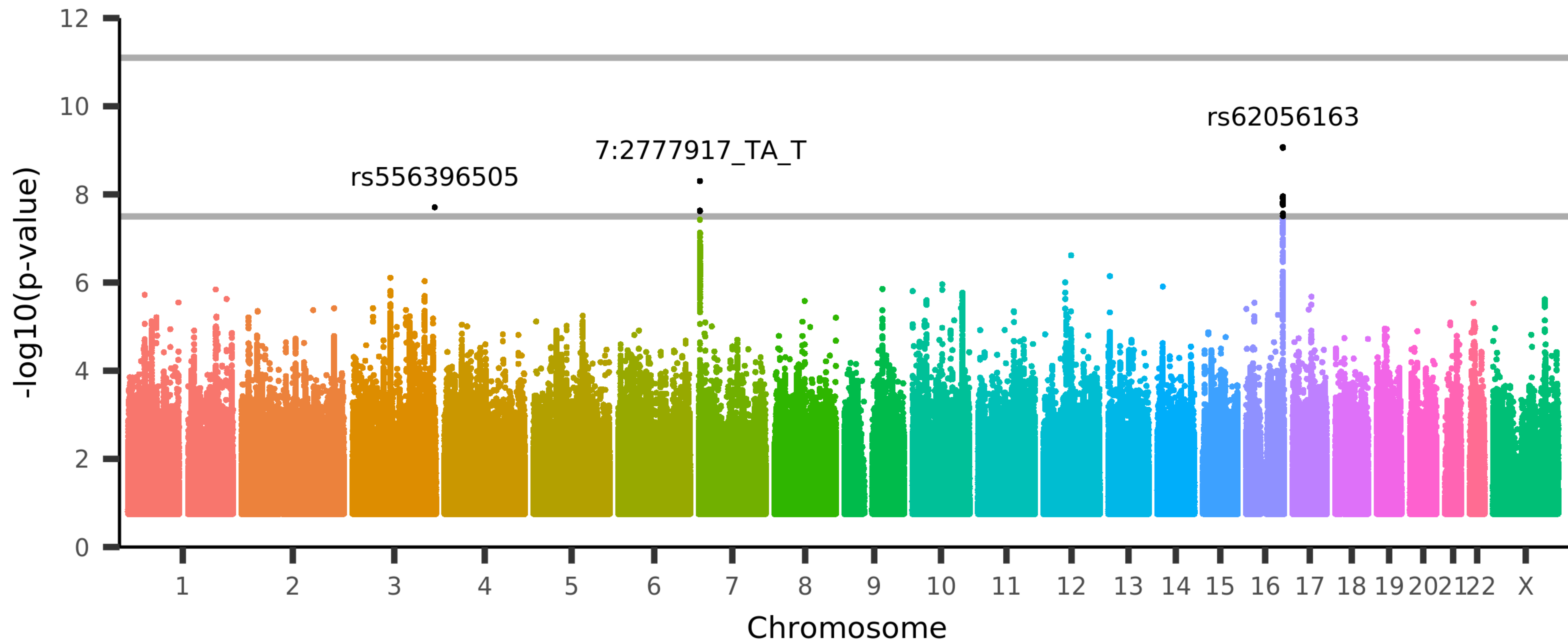

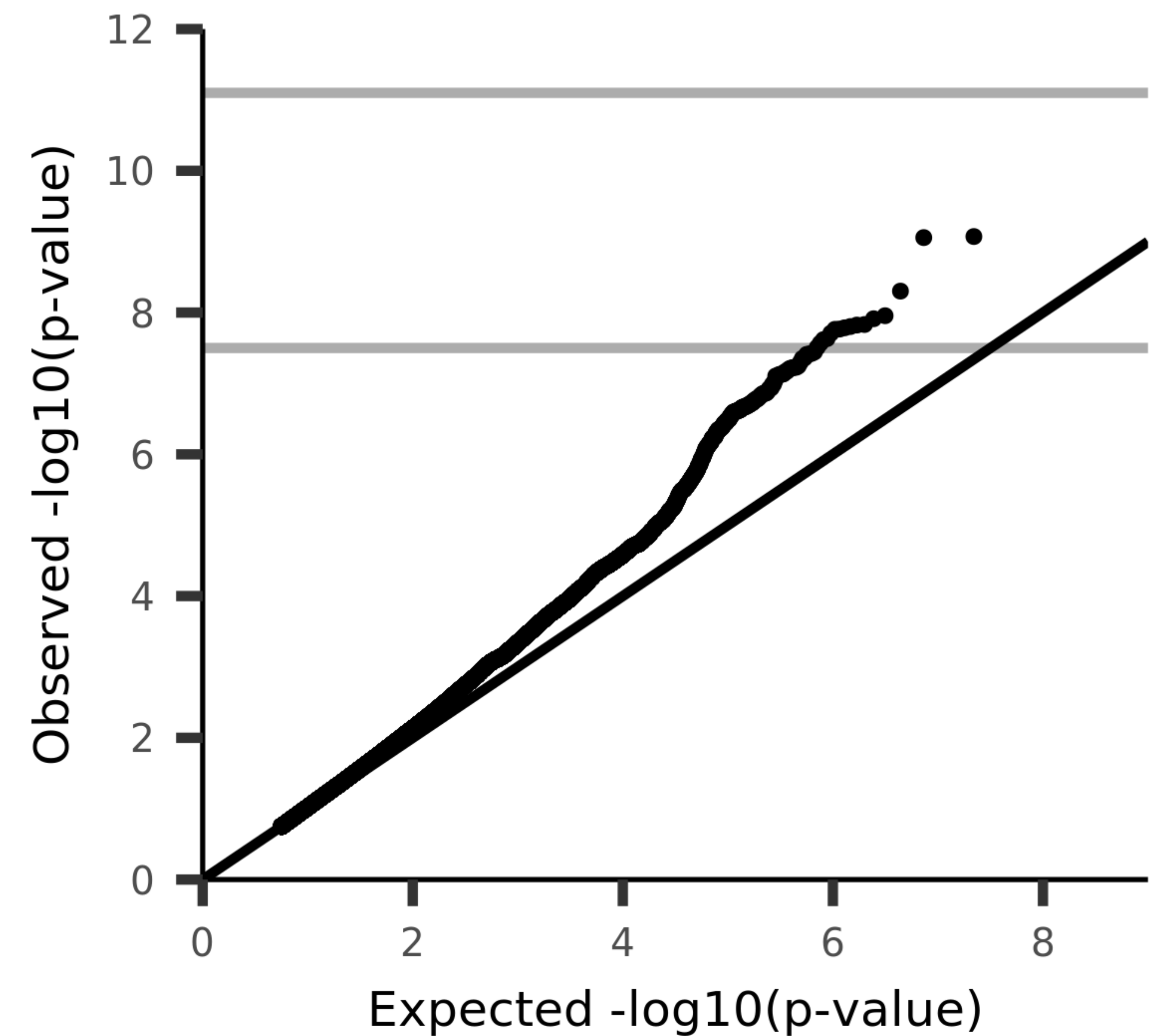

UKB\_ID 25179, (IDP\_dMRI\_TBSS\_MO\_Posterior\_corona\_radiata\_L)

Mean MO (diffusion tensor mode) in posterior corona radiata (left) on FA (fractional anisotropy) skeleton (from dMRI data)