V1589



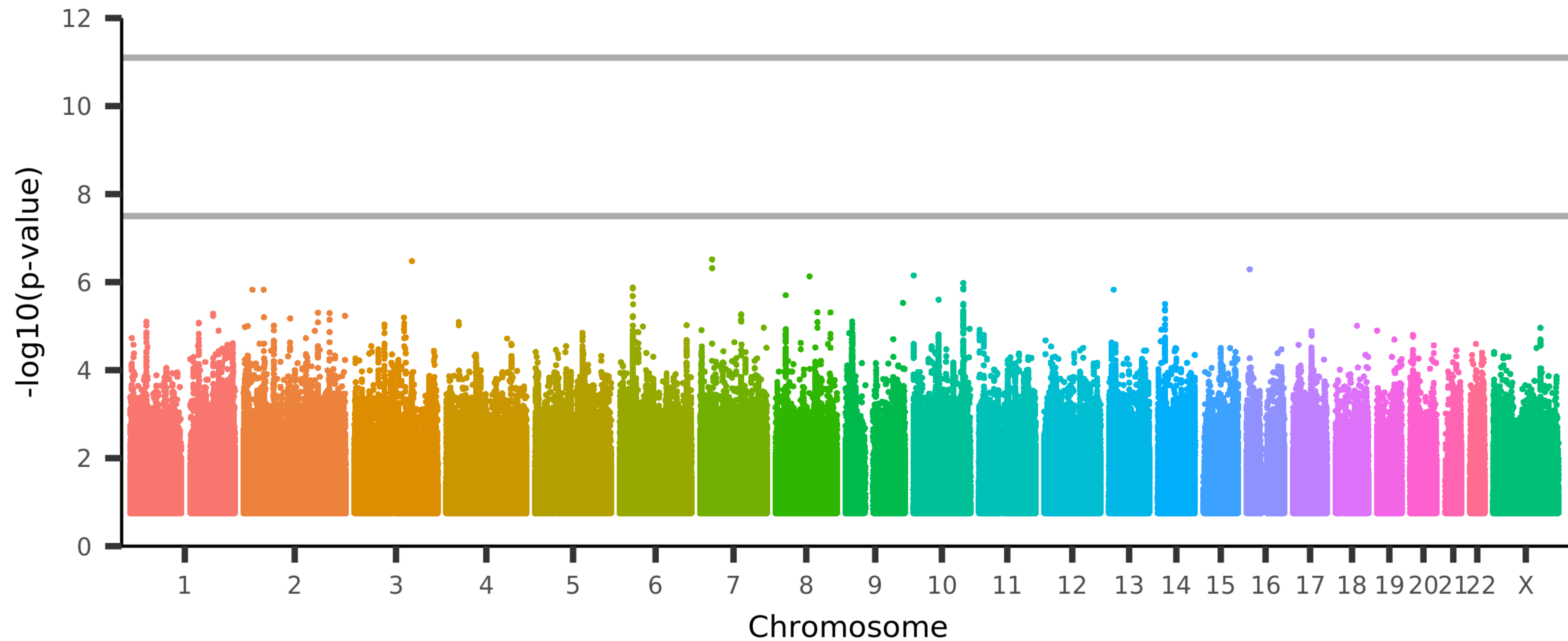

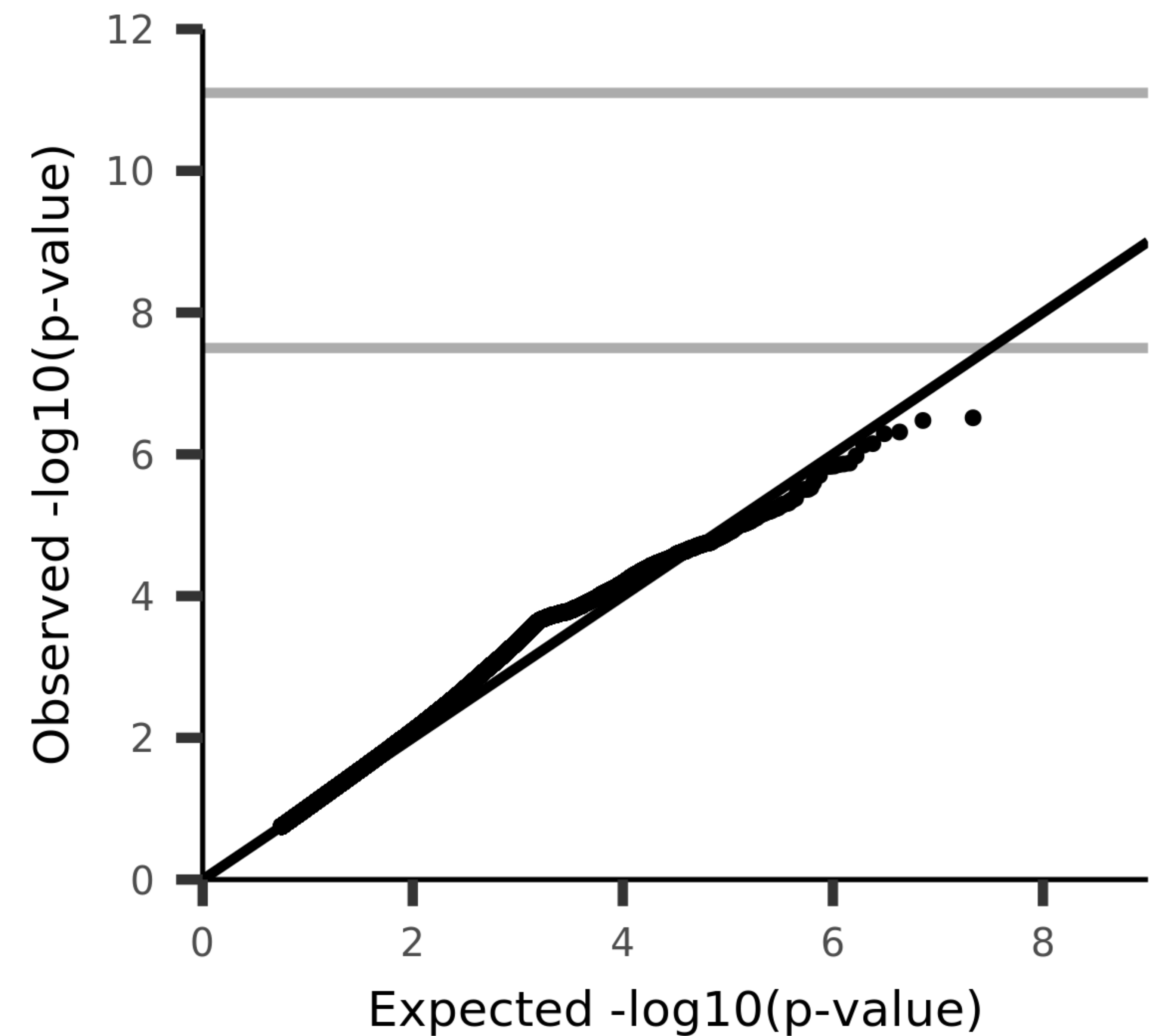

UKB_ID 25556, (IDP_dMRI_ProbtrackX_MO_ilf_I)
Weighted-mean MO (diffusion tensor mode) in tract left inferior longitudinal fasciculus (from dMRI data)