V1600



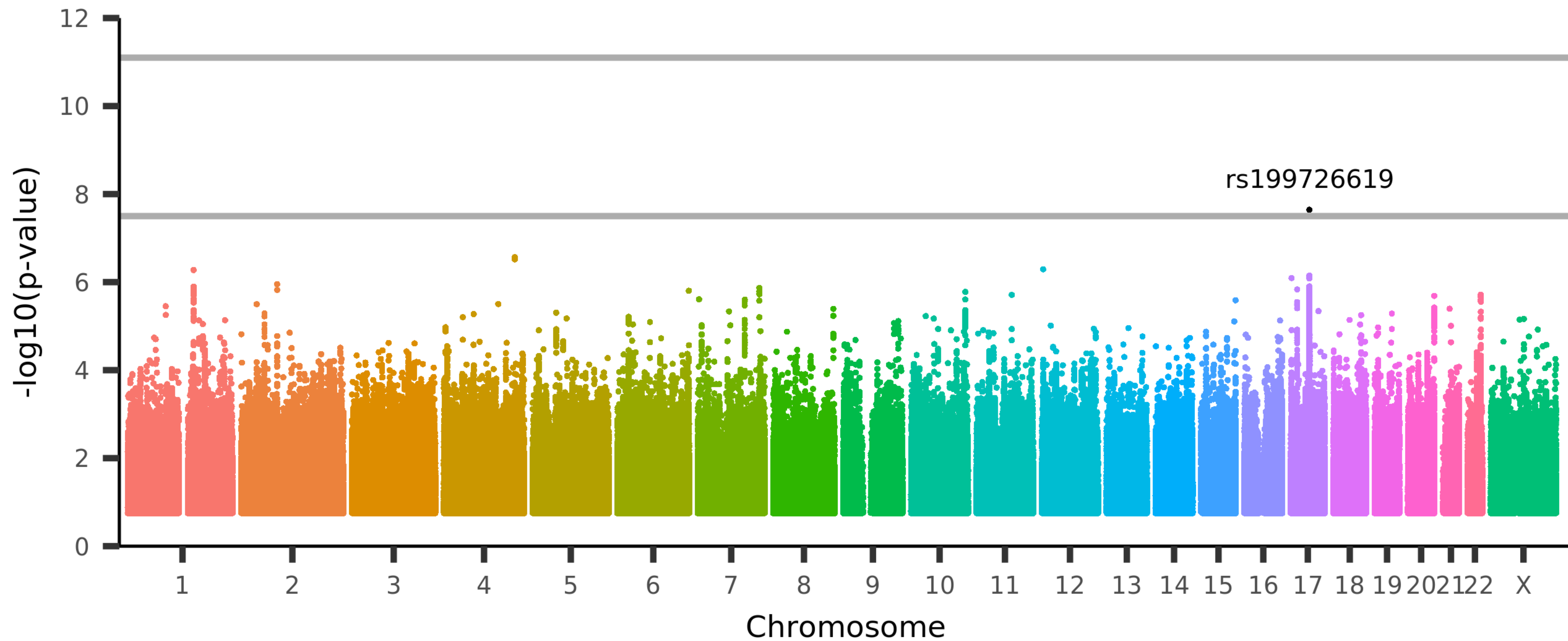

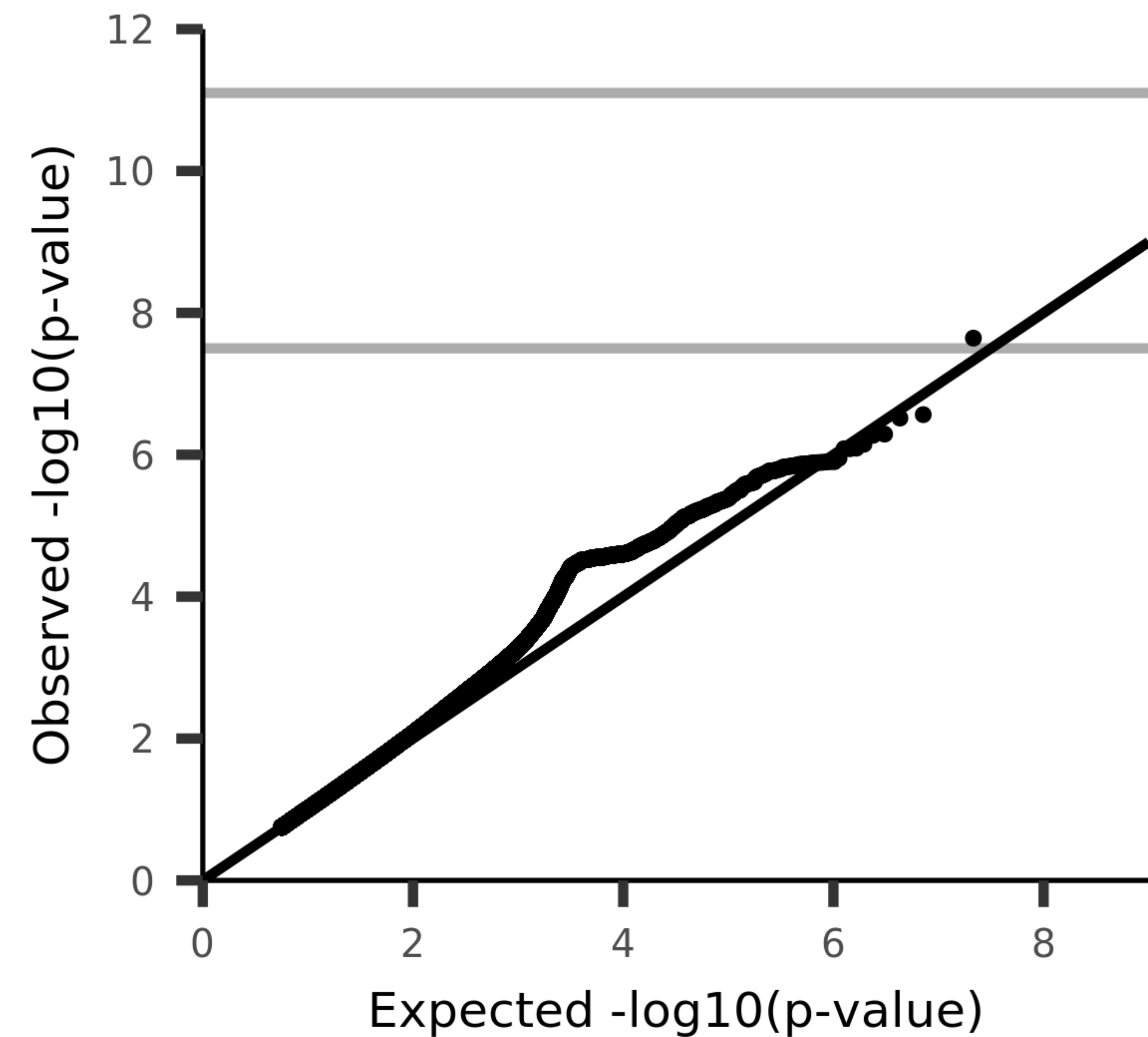

UKB_ID 25567, (IDP_dMRI_ProbtrackX_MO_unc_I)
Weighted-mean MO (diffusion tensor mode) in tract left uncinate fasciculus (from dMRI data)