V1622



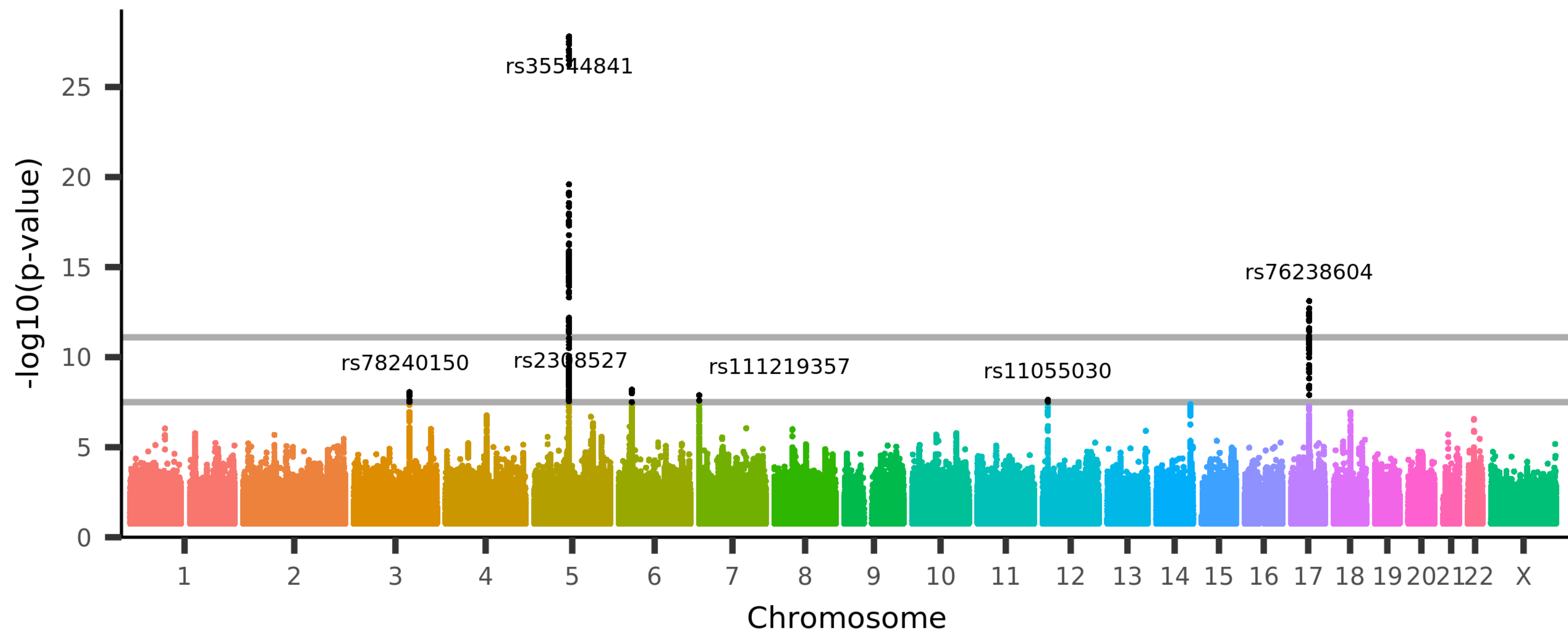

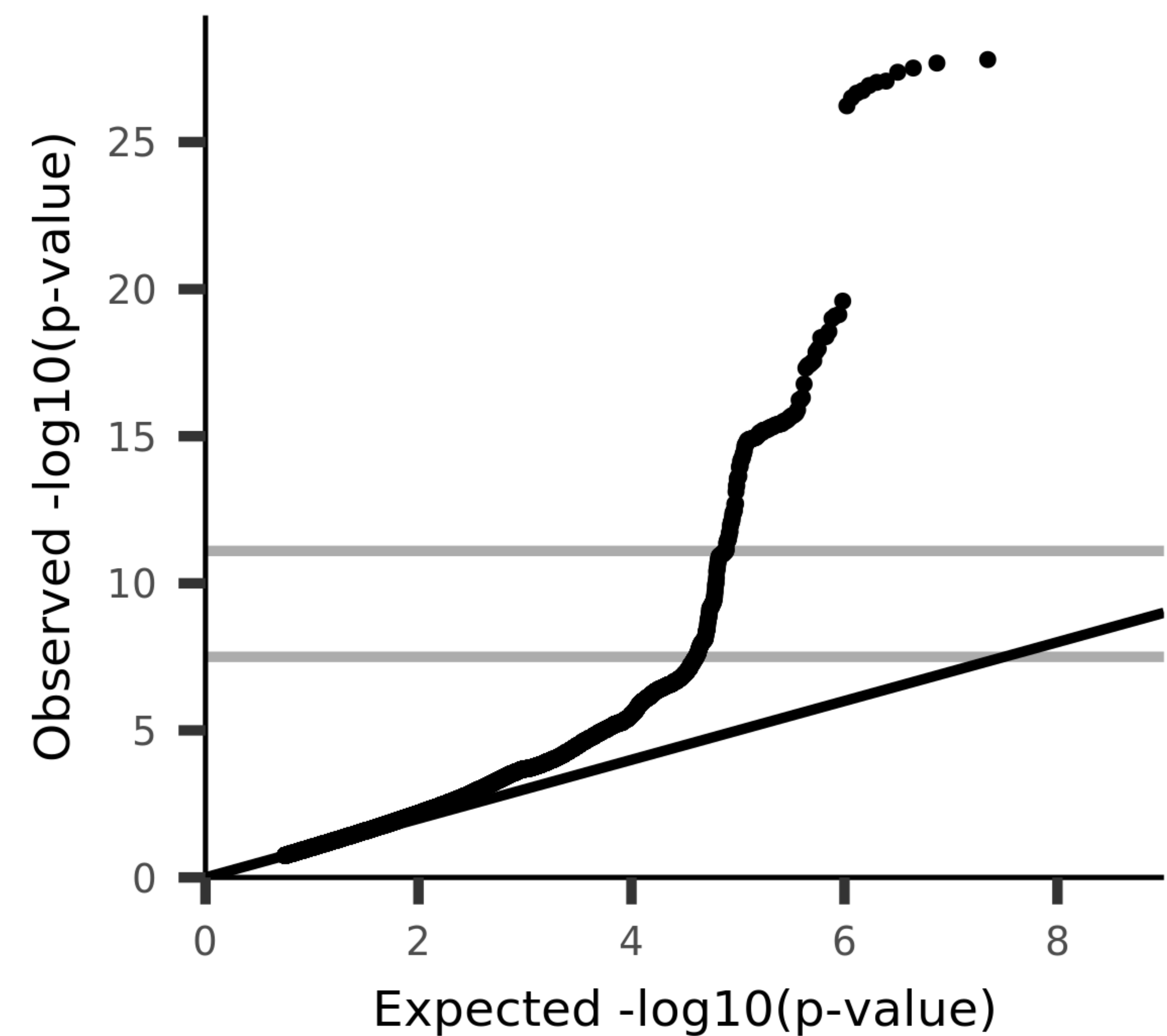

UKB_ID 25124, (IDP_dMRI_TBSS_MD_RetroIenticular_part_of_internal_capsule_R)
Mean MD (mean diffusivity) in retrolenticular part of internal capsule (right) on FA (fractional anisotropy) skeleton (from dMRI data)