V1890



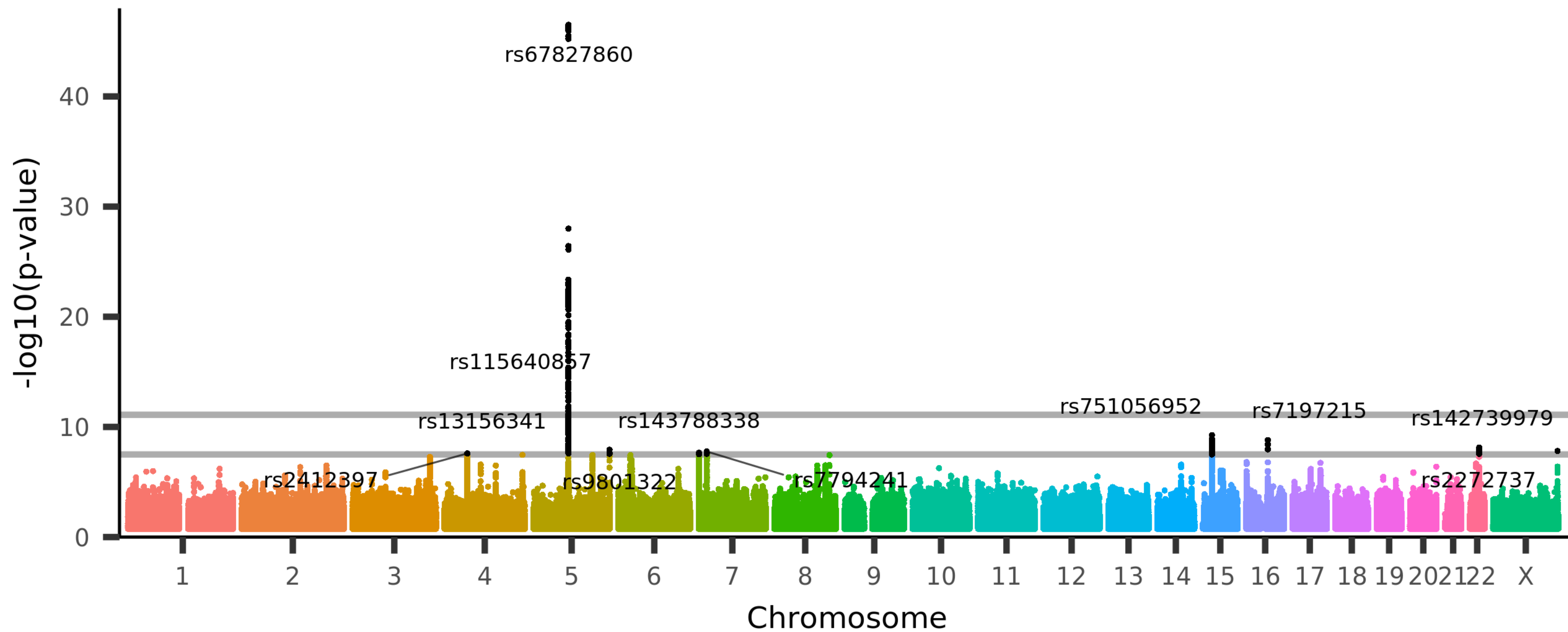

UKB_ID 25638, (IDP_dMRI_ProbtrackX_L3_ilf_r)
Weighted-mean L3 in tract right inferior longitudinal fasciculus (from dMRI data)

