V2060



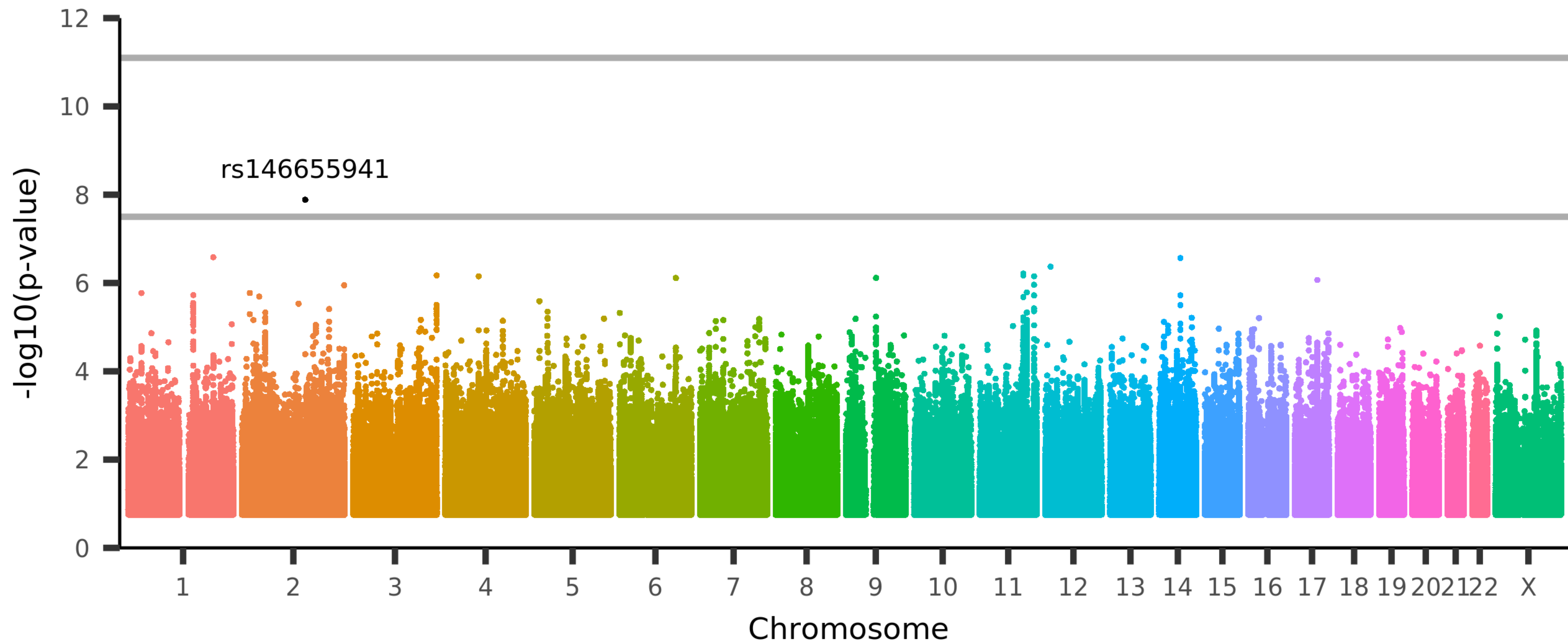

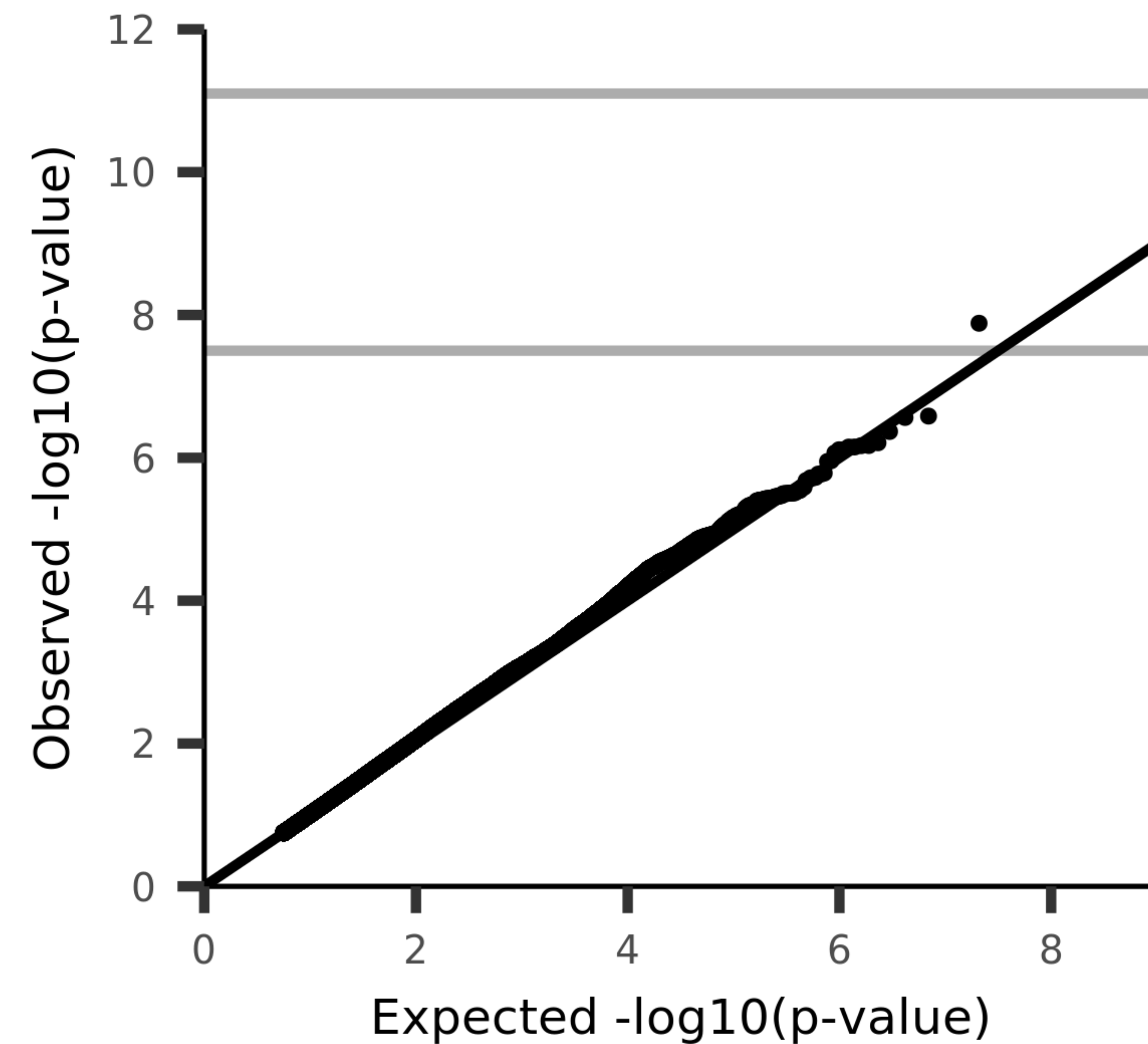

UKB_ID 25448, (IDP_dMRI_TBSS_ISOVF_Medial_lemniscus_R)

Mean ISOVF (isotropic or free water volume fraction) in medial lemniscus (right) on FA (fractional anisotropy) skeleton (from dMRI data)